## **CLINICAL QUIZ**

## Vein of Galen Malformation

REYNU R<sup>1</sup>, KUMAR R<sup>1</sup>, KOSAI NR<sup>1</sup>, FARIZAL F<sup>1</sup>, SHUHAILI MA<sup>1</sup>, RAZMAN J<sup>1</sup>, SHAHIZON AMM<sup>2</sup>

<sup>1</sup>Department of Surgery and <sup>2</sup>Department of Radiology, Universiti Kebangsaan Malaysia Medical Centre, Jalan Yaacob Latif, Bandar Tun Razak, 56000 Cheras, Kuala Lumpur, Malaysia.

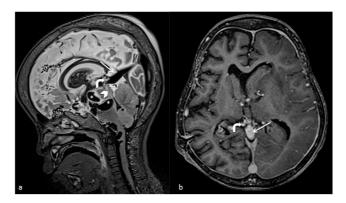

Figure 1: MRI of the brain in sagital T2WI and contrast-enhanced T1 MPRAGE demonstrate multiple serpiginous flow voids (star and bent arrow) representing dilated venous channels. Abnormal vessels (bent arrow) are seen draining into a dilated vein (thin arrow), which in turn drains into the superior sagital sinus. Narrowing of aqueduct of sylvius is marked with an arrowhead.

## **QUESTION**

A 4-year-old child was brought to the Emergency Department with generalized tonic-clonic seizures. Right hemiparesis and unequal pupils were noted during examination. Computed Tomography of brain revealed acute subdural hemorrhage for which an emergency craniotomy and evacuation of clot was performed. Intraoperative finding of abnormal vessels prompted a need to revisit his past surgical history. Three years ago, he was diagnosed with hydrocephalus secondary to cerebral aqueduct stenosis, which eventually led to the insertion of a ventriculoperitoneal shunt. Since then, he has suffered from global developmental delay and

Address for correspondence and reprint requests: Dr. Reynu Rajan, Department of Surgery, Faculty of Medicine, Universiti Kebangsaan Malaysia Medical Centre, Jalan Yaacob Latif, Bandar Tun Razak, 56000 Cheras, Kuala Lumpur, Malaysia. Tel: +603-91456202 Fax: +603-91456684 Email: dr.reynu@gmail.com

infrequent episodes of epilepsy. One month prior to this recent presentation, he was treated for varicella zoster infection and discharged well, five days later. The initial Magnetic Resonance Imaging of brain taken three years earlier is also shown in Figure 1.

What should be the more appropriate cause of hydrocephalus in this patient?

Is there a correlation between varicella zoster infection and the current presentation of acute subdural hemorrhage?

Mail your response to the editorial address (medhealthukm@gmail.com). Answers will be published in the 2015(1) issue of Medicine and Health Journal.